

[Available Issues](#) | [Japanese](#)>> [Publisher Site](#)Author: [ADVANCED](#) | Volume Page
Keyword: | 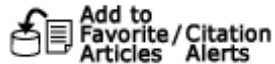 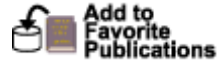 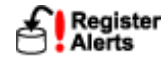 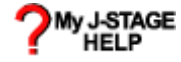 [TOP](#) > [Available Issues](#) > [Table of Contents](#) > [Abstract](#)

PRINT ISSN : 0040-8891

The Bulletin of Tokyo Dental College

Vol. 48 (2007) , No. 2 :67-72

[\[PDF \(221K\)\]](#) [\[References\]](#)

Case of Recurrent Paracoccidioidomycosis in Female 10 Years after Initial Treatment

[Ana Claudia Santos De Azevedo Izidoro](#)¹⁾, [Paulo Cesar Da Silva](#)¹⁾, [Marina De Oliveira Ribas](#)²⁾, [Luciana Reis De Azevedo](#)¹⁾, [Maria Ângela Naval Machado](#)³⁾ and [Antonio Adilson Soares De Lima](#)³⁾

1) Department of Stomatology, School of Dentistry, Pontifical Catholic University of Paraná

2) Department of Oral and Maxillofacial Surgery, School of Dentistry, Pontifical Catholic University of Paraná

3) Department of Oral Pathology, School of Dentistry, Pontifical Catholic University of Paraná

(Received January 12, 2007)

(Accepted May 14, 2007)

Abstract: This report describes a case of recurrence of chronic paracoccidioidomycosis 10 years following the initial diagnosis. A 56-year-old female was admitted to the Dental Clinic of the Pontifical Catholic University of Paraná complaining of oral soreness. Mulberry-like ulcerations were observed on the gingiva, right labial commissure, and vermillion of the lip. The patient reported persistent chronic cough, weight loss, appetite loss and fever. The anamnesis revealed that the patient had developed and been treated for paracoccidioidomycosis 10 years earlier. A biopsy was performed and microscopic examination revealed microabscesses, collections of macrophages organized into granulomas, multinucleated giant cells and *Paracoccidioides brasiliensis*. The patient was treated with Itraconazole and, the oral lesions disappeared within 3 months. Persistent follow-up examination in patients with a history of paracoccidioidomycosis is essential in the management of this disease.

Key words: [Paracoccidioidomycosis](#), [Mouth mucosa](#), [Gingival](#), [Stomatitis](#), [Pathology](#)

[\[PDF \(221K\)\]](#) [\[References\]](#)

To cite this article:

Ana Claudia Santos De Azevedo Izidoro, Paulo Cesar Da Silva, Marina De Oliveira Ribas, Luciana Reis De Azevedo, Maria Ângela Naval Machado and Antonio Adilson Soares De Lima: "Case of Recurrent Paracoccidioidomycosis in Female 10 Years after Initial Treatment". The Bulletin of Tokyo Dental College, Vol. **48**: 67-72 (2007) .

doi:10.2209/tdcpublishation.48.67

JOI JST.JSTAGE/tdcpublishation/48.67

Copyright (c) 2007 by Tokyo Dental College, Japan



[Japan Science and Technology Information Aggregator, Electronic](#)

